DR RAVIKIRAN KANTEM

13/10/2022 17:19:15

55 Years

Male

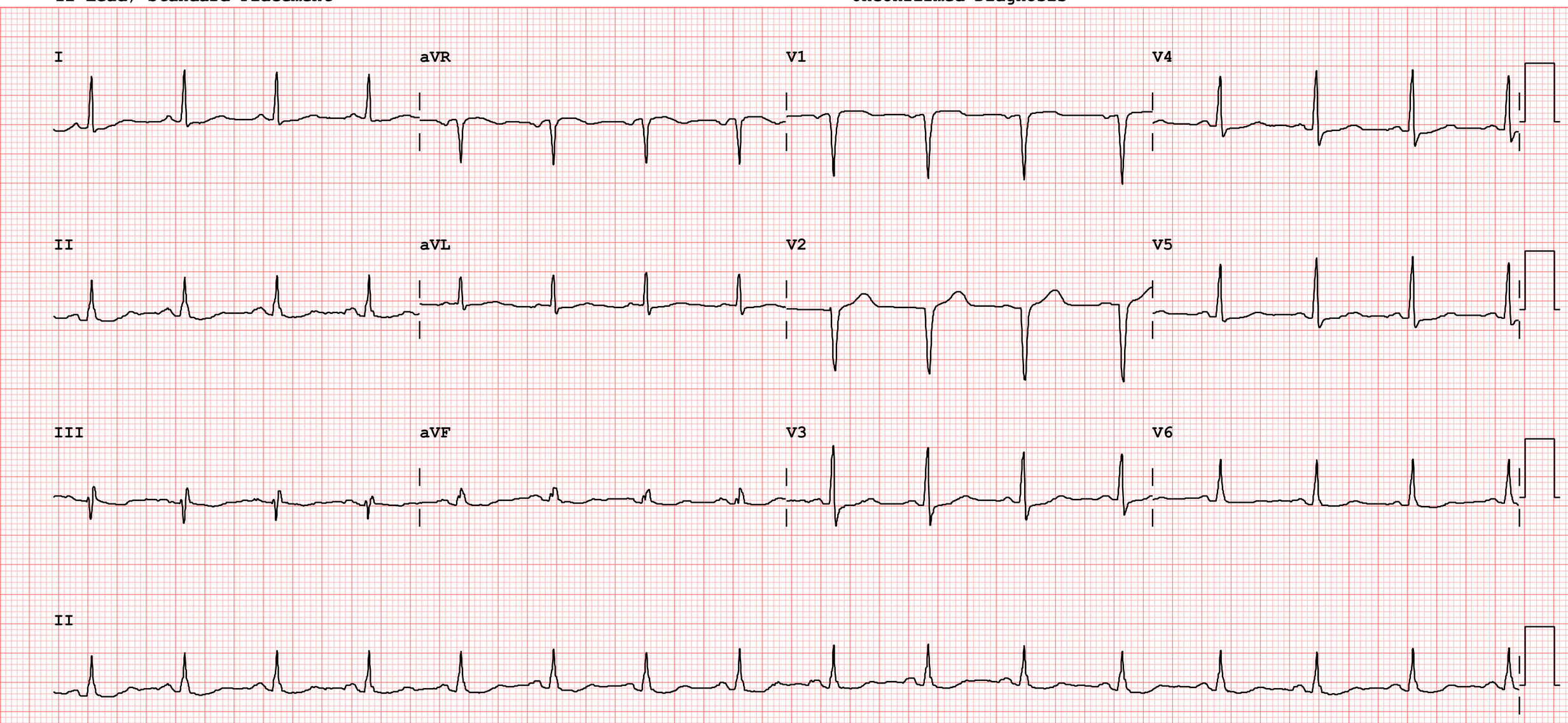
SRINIVASA HEART CENTRE,HNK,WGL.

Rate	93	. SINUS RHYTHM	normal P axis, V-rate 50- 99
RR	645	. ANTEROSEPTAL INFARCT, OLD	Q >40mS, V1-V2
PR	141		
QRSD	80		
QT	343		
QTcB	427		
QTcF	397		
--AXIS--			
P	47		
QRS	36		
T	13		

- ABNORMAL ECG -

12 Lead; Standard Placement

Unconfirmed Diagnosis



Device:

Speed: 25 mm/sec

Limb: 10 mm/mV

Chest: 10.0 mm/mV

F 60~ 0.15-150 Hz

100B CL

P?